

Clinical Image*Open Access, Volume 5***Bilateral polysyndactyly of the fifth toe in a 3-year-old:
A radiographic case study*****Corresponding Author: Ximena Arce**National Major University of San Marcos, Lima,
Peru.

Tel: 51965703367;

Email: ximenanicolle.arce@unmsm.edu.pe

Received: Jul 08, 2024

Accepted: Jul 31, 2024

Published: Aug 07, 2024

Archived: www.jcimcr.org

Copyright: © Arce X (2024).

DOI: www.doi.org/10.52768/2766-7820/3196

Description

This case study presents the radiographic findings of a 3-year-old patient with bilateral polysyndactyly affecting the fifth toes. The X-ray images reveal the presence of additional phalanges in both feet, characterized by fusion of the extra digits with the native fifth toes. Polysyndactyly, a rare congenital anomaly, is typically identified in early childhood; this case highlights the diagnostic role of radiographic imaging in young patients.

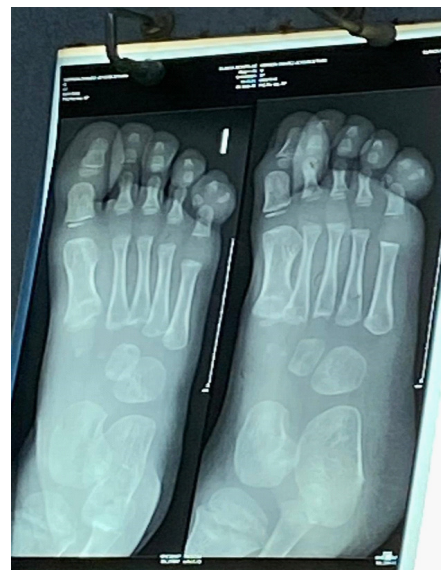

**Figure 1:** Clinical image.**Citation:** Arce X. Bilateral polysyndactyly of the fifth toe in a 3-year-old: A radiographic case study. J Clin Images Med Case Rep. 2024; 5(8): 3196.