

Figure 2: Clinical image.

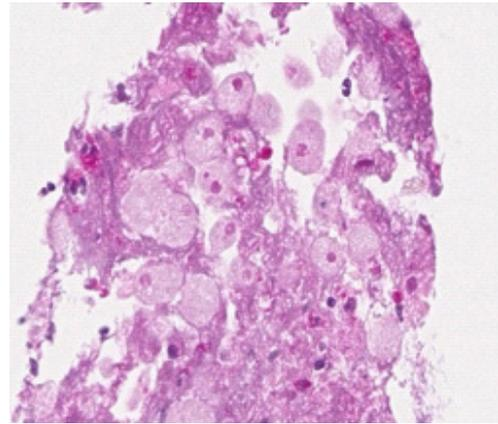

Figure 4: Clinical image.

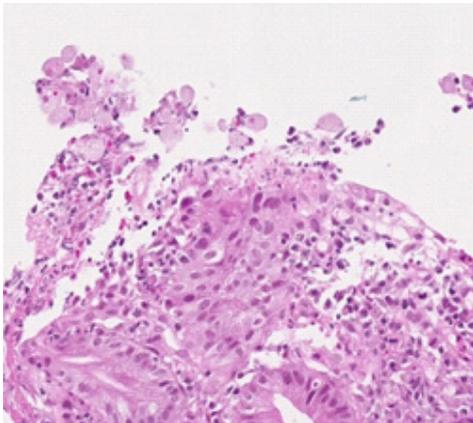

Figure 3: Clinical image.

References

1. Yue B, Meng Y, Zhou Y, et al. Characteristics of endoscopic and pathological findings of amebic colitis. BMC Gastroenterol. 2021; 21: 367.
2. Tanyuksel M, Petri Jr WA. Laboratory diagnosis of amebiasis. Clinical microbiology reviews. 2003; 16(4): 713-29.